

Erosive and Bullous Oral Lesions: Diagnostic Challenges and Clinical Algorithms



Katarzyna Osipowicz^{1,2,3,*}   and Piotr Turkowski³ 

¹Department of Dermatology, Immunodermatology, and Venerology, Medical University of Warsaw, Koszykowa 82a, 02-008 Warsaw, Poland

²Calisia University, Kalisz, Poland

³OT.CO Clinic, Bartycka 24B/U1, 00-716 Warsaw, Poland

© 2025 The Author(s). Published by Bentham Open.

This is an open access article distributed under the terms of the Creative Commons Attribution 4.0 International Public License (CC-BY 4.0), a copy of which is available at: <https://creativecommons.org/licenses/by/4.0/legalcode>. This license permits unrestricted use, distribution, and reproduction in any medium, provided the original author and source are credited.



CrossMark

*Address correspondence to this author at the Department of Dermatology, Immunodermatology, and Venerology, Medical University of Warsaw, Koszykowa 82a, 02-008 Warsaw, Poland, Calisia University, Kalisz, Poland and OT.CO Clinic, Bartycka 24B/U1, 00-716 Warsaw, Poland; Tel: (+48 22) 502 19 73; E-mails: osipowicz.kasia@gmail.com, submisjeosipowicz@gmail.com

Published: November 06, 2025

Cite as: Osipowicz K, Turkowski P. Erosive and Bullous Oral Lesions: Diagnostic Challenges and Clinical Algorithms. Open Dent J, 2025; 19: e18742106402804. <http://dx.doi.org/10.2174/0118742106402804251020065530>



Send Orders for Reprints to
reprints@benthamscience.net



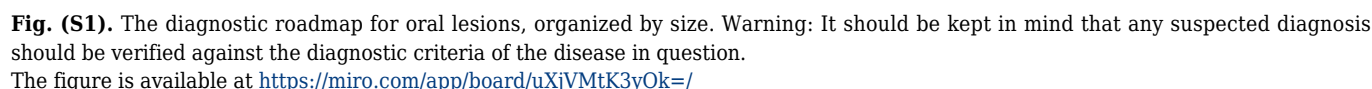

DISCLAIMER: The above article has been published, as is, ahead-of-print, to provide early visibility but is not the final version. Major publication processes like copyediting, proofing, typesetting and further review are still to be done and may lead to changes in the final published version, if it is eventually published. All legal disclaimers that apply to the final published article also apply to this ahead-of-print version.